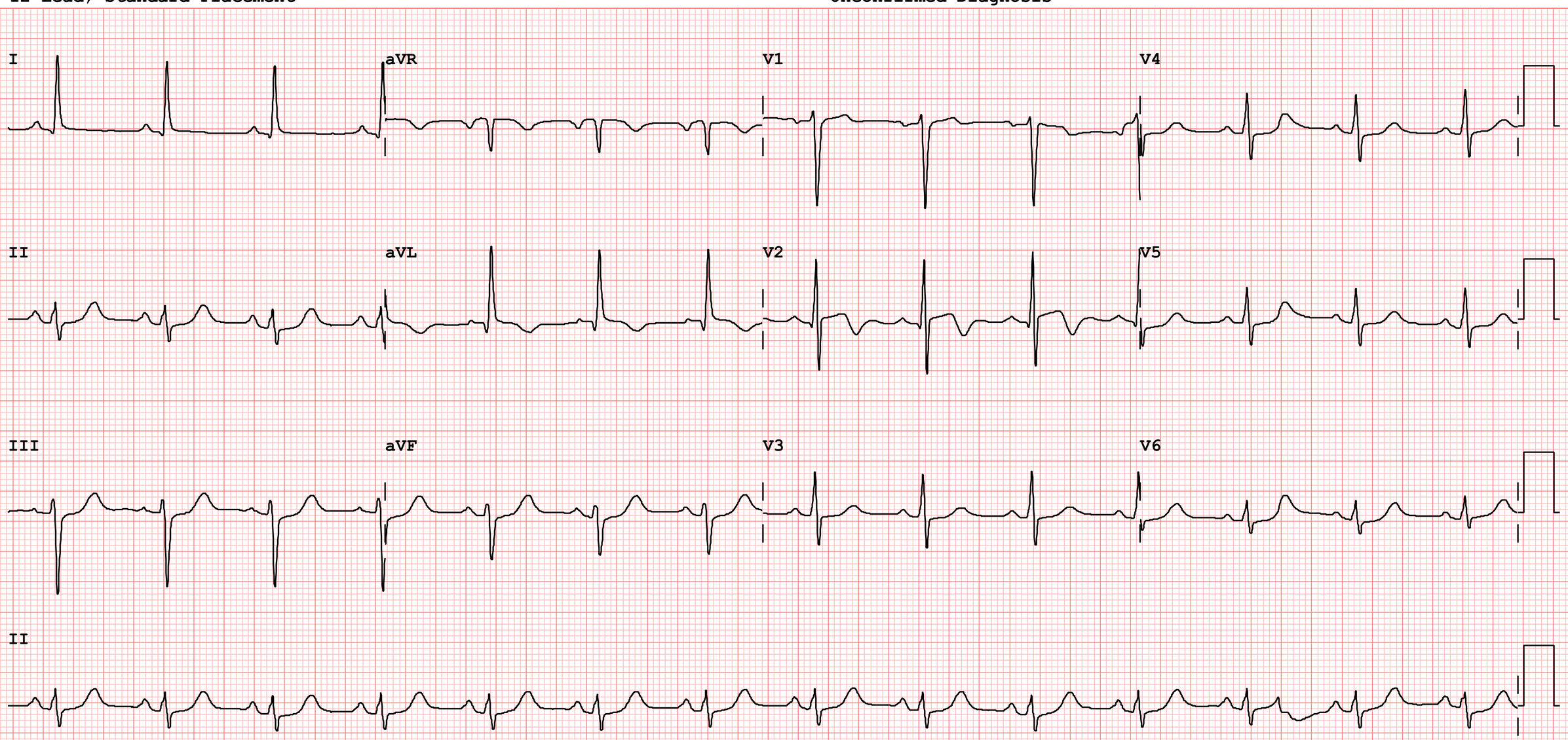
gade chendramogili 15/04/2022 19:26:11

78 Years Male SRINIVASA HEART CENTRE,HNK,WGL.

Rate	83	. SINUS RHYTHM	normal P axis, V-rate 50- 99
RR	723	. ABNORMAL R-WAVE PROGRESSION, EARLY TRANSITION	QRS area>0 in V2
PR	154	. LEFT VENTRICULAR HYPERTROPHY	multiple voltage criteria
QRSD	91	. ABNRM T, CONSIDER ISCHEMIA, ANTEROLATERAL LDS	T <-0.20mV, I aVL V2-V6
QT	380		
QTcB	447		
QTcF	423		
--AXIS--			
P	47		
QRS	-27		
T	89		

- ABNORMAL ECG -

12 Lead; Standard Placement Unconfirmed Diagnosis



Device: Speed: 25 mm/sec Limb: 10 mm/mV Chest: 10.0 mm/mV F 60~ 0.15-150 Hz 100B CL P?